Received: 2003.01.10 Accepted: 2003.05.22 Published: 2004.00.00	Ilizarov method for wound closure and bony union of an open grade IIIB tibia fracture
	John E. Mullen, M.D., S. Robert Rozbruch, M.D., Arkady Blyakher, M.D., David L. Helfet, M.D.
	Limb Lengthening Service, Orthopedic Trauma Service, Hospital for Special Surgery, New York, New York
	Summary
Background:	The treatment of tibia fractures with a critical sized wound is complicated. When primary closure is not possible, the classic options are rotational or free flap coverage. Soft-tissue coverage is critical to avoid infection. There are instances when flap coverage is not an option. We present an alternative technique for simultaneous bone healing and soft tissue closure using the Ilizarov method.
Case report:	A grade IIIB open tibia fracture was treated with an Ilizarov external fixator. Wound debridement, removal of loose bone fragments and gradual compression across the fracture site led to bony shortening and union. Soft tissue transport led to secondary wound closure. An excellent anatomic and functional outcome resulted.
Conclusions:	This technique of bone and soft-tissue transport may prove useful in the treatment of tibia fractures with difficult to close wounds or for patients who are not candidates for flap coverage.
Key words:	llizarov • tibia • wound
Full-text PDF:	http://www.crcpr-online.com/pub/vol_5/no_1/3389.pdf
Word count:	1506
Tables: Figures:	- 8
References:	19
Author's address:	GS. Robert Rozbruch, M.D., Hospital for Special Surgery, 535 East 70th Street, New York, New York 10021, phone: (212) 606-1415, fax: (212) 774-2744, e-mail: Rozbruchsr@hss.edu

BACKGROUND

Open fractures of the tibial shaft are both common and may be fraught with complications. Malunion, delayed union, nonunion, and infection are all seen regularly after open tibia fractures [1,2,3,4,5]. The subcutaneous location of the tibia places the leg at risk for skin loss at the time of fracture. Delay in closure of open tibia wounds has been associated with an increased prevalence of late infection [6]. With any exposed tendon or bone, wound coverage becomes a necessity.

Soft tissue flaps are the most commonly employed method of obtaining wound coverage. Flap coverage can be performed with a local rotational muscle flap, a free vascularized muscle flap or a local fasciocutaneous flap [7]. The type of flap used is based on the location of the wound. In the proximal third of the tibia, a gastrocnemius rotational flap is used. In the middle third, soleus, medial gastrocnemius, and tibialis anterior rotational flaps have all been advocated, while for wounds in the distal third of the tibia, a free vascularized muscle flap is required [8].

Open fractures of the tibia, with associated vascular injuries, have historically had a very poor outcome [9]. This poor prognosis has prompted some to call for early amputation in select cases [10].

Ilizarov external fixation has also proven to be a valuable method for treating open tibia fractures. The ability of the frame to stabilize a fracture, provide compression at the fracture site, and allow access to the soft tissues makes it an integral tool in the management of severe tibia fractures. Metaphyseal fractures with significant shaft extension and fractures with short periarticular fragments are examples of situations in which an Ilizarov frame is frequently employed [11].

Recently, the Ilizarov technique has been used to close chronic soft tissue defects of the tibia. Soft tissue has been transported along with bone to close large defects [12]. Skin traction employing hooks and an Ilizarov frame has also been used with success to close tibial wounds [13]. This case report will discuss the closure of a 4×4.5 centimeter (cm) distal leg wound over the subcutaneous surface of the tibia that resulted from an open grade IIIB tibia fracture [14]. The wound was closed with an Ilizarov frame utilizing gradual compression across the segmental fracture site and wound. This technique using closure, rather than coverage, may provide an answer for difficult tibia wounds.

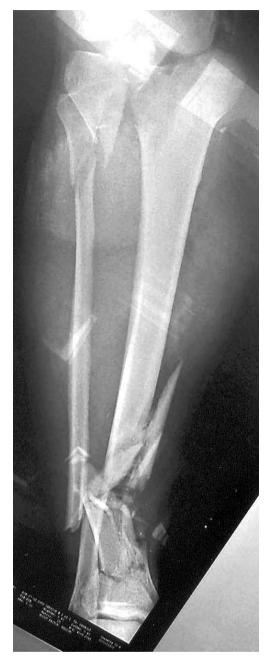

Figure 1. Injury anteroposterior (AP) radiograph of tibia and fibula

CASE REPORT

The patient is a 49-year-old man who was struck by a car while riding a motorcycle. The patient sustained a right intertrochanteric hip fracture, a right femoral shaft fracture, a right tibial plateau fracture, a right grade IIIB open tibial shaft fracture of the distal onethird of the tibia, a right calcaneocubiod fracture dislocation, a right Lis Franc fracture dislocation and multiple right metatarsal fractures (Figure 1).

During the patient's trauma work-up he was noted to have an absent dorsalis pedis pulse and first web space



Figure 2. Leg wound at the time of Ilizarov frame application

numbness. Angiography was done and showed disruption of the anterior tibial artery at the level of the tibial shaft fracture. Other than a scalp laceration the remainder of the trauma work-up was negative.

The patient was brought to the operating room and underwent an open reduction and internal fixation of his right hip, a retrograde nailing of his right femur, an open reduction and internal fixation of his tibial plateau fracture and placement of a hybrid external fixator on his right tibia. The distal tibia fracture was severely comminuted with a large segmental fragment and significant medial bone loss (Figure 1). At the time of admission, the distal tibial wound was approximately 3 cm in length with exposed bone that had been stripped of its periosteum. The surrounding tissue was thin and poorly vascularized and would experience breakdown during the postoperative period. Over the next month the patient was brought back to the operating room for repeat debridements of his right tibia, as well as fixation of his right foot fractures, and a resection of his right first ray. After this time the patient was left with a 4.5 x 4 cm open wound on the anteromedial portion of his right distal tibia with exposed fragments of comminuted bone in the wound. Different treatment options were considered to achieve wound closure and bony union, and a novel approach was selected.

The patient was brought back to the operating room and his right tibia wound was once again debrided. All loose, exposed, and desiccated bone was removed



Figure 3. Leg wound one month after Ilizarov frame application

from the wound, the hybrid external fixator was removed, and an Ilizarov external fixator was placed on the tibia. Gradual compression of 1-2 millimeter (mm)/day was started at the wound/fracture site and over the next two months complete wound healing occurred (Figures 2,3,4). One inch of shortening occurred as a result of the initial debridement of desiccated bone fragments and compression of the comminuted fracture. The fracture was fully healed and the frame removed at five months (Figures 5 and 6). At one year follow-up the patient had right knee range of motion of 0 to 135º. He had 0º of dorsiflexion and 30° of plantarflexion of his right ankle. His right ankle dorsiflexion strength was four out of five and plantarflexion strength was five out of five. He had no complaints of hypersensitivity or cold intolerance. The patient was then full weight bearing without pain and was wearing a one-inch shoe lift to account for his leg length discrepancy. He then underwent an ipsilateral femoral lengthening of one inch to equalize his leg lengths. At two year follow-up, he has full mobility of his knee. His ankle and foot continue to function well with no change in mobility.

DISCUSSION

Open fractures of the tibia with associated vascular injury are a difficult problem to treat. Vascular injury impedes soft tissue healing and has been shown to double the rate of anastomotic thrombosis during free flap reconstruction [15]. Deep infection, malunion, delayed union, and nonunion have all been reported



Figure 4. Leg wound two months after Ilizarov frame application

after these fractures [1,2,3,4,5]. Treatment options may be limited, especially with fractures of the distal third of the tibia. In this region, distally based muscle flaps and fasciocutaneous flaps have been used with varying amounts of success [16,17]. The primary option for coverage of the distal third of the tibia is a free flap. When a free flap is not possible or has failed, a cross-leg flap remains a useful option despite its significant morbidity.

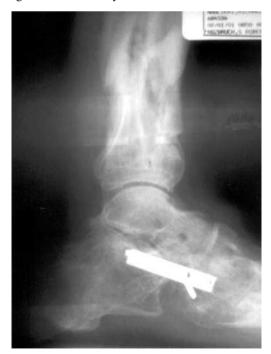

Figure 6. Lateral radiograph of the distal tibia and fibula after union

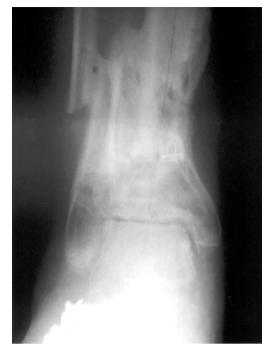

Figure 5. AP radiograph of distal tibia and fibula after union

With comminuted, open fractures of the distal third of the tibia open reduction internal fixation and intramedullary nailing may have a limited role. Bone grafting may used to fill bony defects but it has its own associated morbidity [18]. With these fractures, Ilizarov external fixation may be used to achieve fracture union as well as wound closure. New methods employing the Ilizarov technique may provide distinct advantages regarding the soft tissues. These advantages may include fewer indications for rotational and free flap wound coverage, less need for amputation, fewer infections, and shorter treatment time. In addition the surgery is performed using percutaneous technique with limited exposure to minimize soft tissue trauma. Postoperatively the frame allows adjustability as well early weight bearing through axially dynamized stable fixation [19].

Defects in the bone and soft tissue of the tibia may be treated with debridement followed by an acute or gradual approximation of the bone ends. Compression is then employed at the fracture site, which also provides closure of the soft tissue defect. This monofocal approach leads to some limb shortening as in the present case [11] (Figure 7).

Alternatively, a bifocal approach can be used [11] (Figure 8). The bone and soft tissue defect is treated with compression and shortening at the injury site with a synchronized distraction and lengthening at a level outside the zone of injury. This technique achieves union while simultaneously treating any

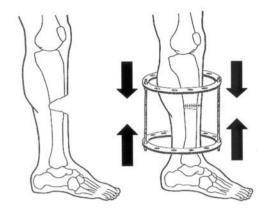

Figure 7. Bone and soft tissue defect treated with monofocal method

preexisting or iatrogenic limb length discrepancy. A low energy percutaneous osteotomy is performed in the proximal metaphysis of the tibia. Compression and shortening are employed at the fracture/wound while simultaneous distraction and lengthening of the osteotomy occurs. The tibial wound may be closed acutely or subacutely with the aid of the compression that is occurring at the fracture site.

In the present case, the goal was to obtain wound closure and fracture healing. The concept of the previously mentioned techniques was used, but simultaneous proximal tibia lengthening was precluded because of an associated tibial plateau fracture and the presence of a plate. It was decided that lengthening, if necessary, would be performed after all healing had occurred. Lengthening of his femur was done one year later to equalize his leg lengths and avoid his previously traumatized tibia.

Our experience is limited, but this may serve as an additional tool in the treatment of open tibia fractures. As far as we can determine this technique has not been previously published.

REFERENCES

- Chapman MW, Olson SA: Open fractures. In: Rockwood CA Jr., Green DP, Bucholz RW, et al. eds. Fractures in Adults, 4th ed. Philadelphia: Lippincott-Raven; 1996: 305-352.
- Helfet DL, Howey T, Dipasquale T, et al. The treatment of open and/or unstable tibia fractures with an unreamed double locked tibial nail. Orthop Rev 1994; 23(suppl):9-17.
- Sanders R, Jersinovich I, Angel, et al. The treatment of open tibial shaft fractures using an interlocked intramedullary nail without reaming. J Orthop Trauma 1994; 8:504-510.
- Singer RW, Kellam JF. Open tibial diaphyseal fractures: Results of unreamed locked intramedullary nailing. Clin Orthop 1995; 9:77-120.
- 5. Tornetta P, Bergnman M, Watnik, et al. Treatment of grade IIIB open tibia fractures: a prospective randomized comparison of external

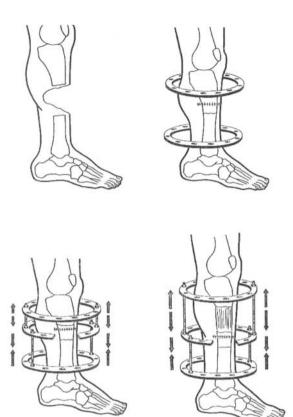

Figure 8. Bone and soft tissue defect treated with bifocal method

CONCLUSIONS

The Ilizarov external fixator has long been established as an effective tool for treating difficult tibia fractures and it may prove to equally effective in dealing with the soft tissue aspect of these injuries. Utilizing compression at the fracture site will not only promote bone healing, but may allow closure of wounds that previously required flap coverage or amputation.

fixation and non-reamed locked nailing. J Bone Joint Surg 1994; 76B:13-19.

- Cierney G III, Byrd HS, Jones RE. Primary versus delayed soft tissue coverage for severe open tibia fractures: A comparison of results. Clin Orthop 1983; 178:54-63.
- Olson SA. Open fractures of the tibial shaft. In: Springfield DS, ed. Instructional Course Lectures Volume 46. Rosemont: AAOS; 1997: 293-302.
- Chapman JR, Henley MB, Agel J, et al. Comparison of unreamed tibial nails and external fixators in the treatment of grade I and II tibial shaft fractures. Orthop Trans 1995;19: 143-144.
- 9. Caudel RJ, Stern PJ. Severe open fractures of the tibia. J Bone Joint Surg 1987; 69A:801-807.

- Hansen ST. The type IIIC tibial fracture. J Bone Joint Surg 1987; 69A:799-800.
- Ilizarov GA. The treatment of fractures. In: Perosseous Osteosynthesis, Berlin, Springer-Verlag; 1992: 369-452.
- 12. Paley D, Maar DC. Ilizarov bone transport treatment for tibial defects. J Orthop Trauma 2000; 14:76-85.
- Kocialkowski A, Marsh DR, Shackley DC. Closure of the skin defect overlying infected nonunion by skin traction. Br J Plast Surg 1998; 51:307-10.
- Gustillo, RB, Anderson JT. Prevention of infection in the treatment of one thousand and twenty-five open fractures of long bones: retrospective and prospective analysis. J Bone Joint Surg 1976; 58A:453-458.
- Khouri RK, Shaw WW. Reconstruction of the lower extremity with microvascular free flap: a 10-year experience with 304 consecutive cases. J Trauma 1989; 29:1086-94.
- Fix RJ, Vasconez LO. Fasciocutaneous flaps in reconstruction of the lower extremity. Clin Plast Surg 1991; 18:571-582.
- Landi A, Sorgani O, Monteleone M. The extensor digitorum brevis muscle island flap for soft-tissue loss around the ankle. Plast Reconstr Surg 1985; 75:892-897.
- Goulet JA, Senuas LE, DeSilva GL, et al. Autogenous iliac crest bone graft. Complications and functional assessment. Clin Orthop 1997; 339:76-81.
- Chao EY, Aro HT, Lewallen DG, et al. The effect of rigidity on fracture healing in external fixation. Clin Orthop 1989; 241:24-35.